Report

Echo Lab, Philips Healthcare

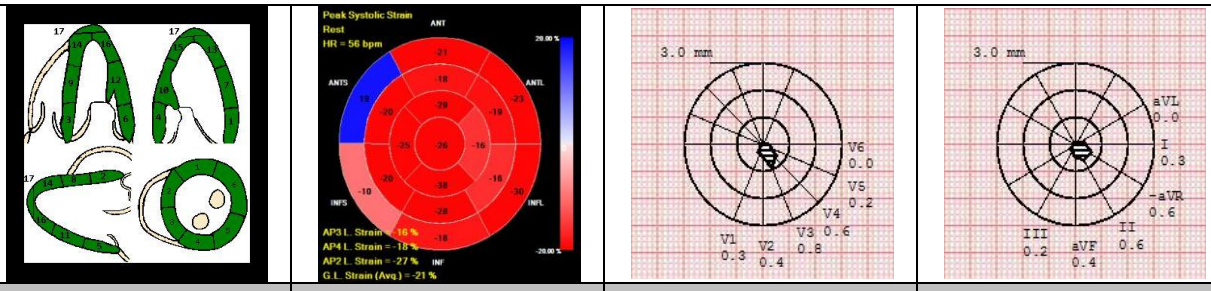
PHILIPS

Demographics

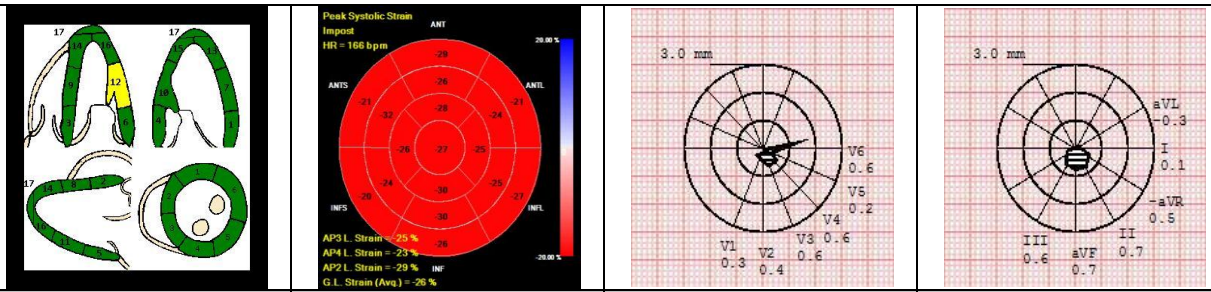
Patient Name:	CONNECT, ECG		
Patient ID:	12261620100224	**Date of Birth:**	3/8/1987
Gender:	Male	**Age:**	
Height:	1.6764 m	**Weight:**	54.432 Kg
Study Date:	2/17/2010	**Sonographer:**	
Ref. Physician:	Cardiologist		

Advanced Analysis

1 - Rest **HR:** 59 BPM **WMSI:** 1 **%Normal:** 100



2 - Impost **HR:** 102 BPM **WMSI:** 1.06 **%Normal:** 94.12



WMS Legend				
	0 - Not Scored	0 - Not Visualized	1 - Normal	2 - Hypokinetic
	3 - Akinetic	4 - Dyskinetic	5 - Aneurysmal	

Draft - Demonstration Software - Not for Official Interpretation - CONNECT, ECG - Patient ID:12261620100224 - Study Date:2/17/2010

Procedure Description

Protocol Name: EXERCISE 2 STAGE 5 VIEW

Study Description: Stress Echo

Summary

Essentially normal stress study

Findings

The left ventricular wall motion is normal. No regional wall motion abnormalities noted.

Comments

Signatures

Electronically signed by: Grotenhuis, Neal **Date:** 6/27/2012